



Case Report

Fatal agranulocytosis associated with Metamizole treatment in a 16-year-old girl

Packo Dieu-le-veut Saint-Cyr Sylvestre^{1*}, Nanho Danho Clotaire¹, N'dhatz Comoe Emeraude¹, Boidy Kouakou¹, Camengo Police Serge Magloire², Diakité Mamady³, Mbelesso Pascal⁴ and Koffi Kouassi Gustave¹

¹Department of Clinical Hematology, Yopougon Teaching Hospital, Abidjan, Côte d'Ivoire

²Department of Hepato-Gastroenterology, "Amitié sino-Centrafricaine" Teaching Hospital, Central African Republic

³Department of Clinical Hematology, DONKA Teaching Hospital, Guinea Conakry

⁴Department of Neurology, "Amitié sino-Centrafricaine" Teaching Hospital, Central African Republic

Abstract

Agranulocytosis is one of the common reasons of consultation in hematology. It's life-threatening because of an infection risk. The metamizole is a drug, known for its potential rare danger of inducing a severe agranulocytosis. However, it remains widely used because of its beneficial effect analgesic and antipyretic. We report in this study, a case of a girl who was 16 years old, referred for severe agranulocytosis, and appeared two weeks after treatment with Novalgin. The clinico-biological symptoms were dominated by Streptococcal septicemia with an infectious pulmonary and digestive focus. The blood cell count confirmed a severe agranulocytosis with total disappearance of neutrophils. Despite broad-spectrum antibiotic therapy and stimulation with hematopoietic growth factor, the clinical evolution was fatal in the short term. What motivates us to add this case to those of the literature in order to remind practitioners about the danger of this drug, and to promote has doubled of vigilance during use.

More Information

*Address for Correspondence: Packo Dieu-le-Veut Saint-Cyr Sylvestre, Department of Clinical Hematology, Yopougon Teaching Hospital, Abidjan, Côte d'Ivoire, Tel: 0022589542209; Email: stcyrpacko@yahoo.fr

Submitted: 20 September 2019 **Approved:** 01 October 2019 **Published:** 02 October 2019

How to cite this article: Saint-Cyr Sylvestre PD, Clotaire ND, Emeraude NC, Kouakou B, Magloire CPS, et al. Fatal agranulocytosis associated with Metamizole treatment in a 16-year-old girl. Arch Case Rep. 2019; 3: 035-037.

DOI: dx.doi.org/10.29328/journal.acr.1001019

Copyright: © 2019 Saint-Cyr Sylvestre PD, et al. This is an open access article distributed under the Creative Commons Attribution License, which permits unrestricted use, distribution, and reproduction in any medium, provided the original work is properly cited

Keywords: Agranulocytosis; Novalgin



Introduction

The term agranulocytosis indicates a total absence of neutrophils in the peripheral blood. In practice, it's used when this number is less to 0.5 g/l [1]. This is one of the most reasons of consultation in hematology with a variety of etiologies. Among the causes, the drug-induced agranulocytosis is common. Novalgin, known as metamizole, has been on sale since 1922 [2]. Its use has been banned in the United States since 1977 by the Food and Drug Administration and then in several European countries because of its potential danger capable to induce fatal agranulocytosis [3,4]. However, it's still used in many countries of Africa, Asia and Europe by many medical specialties because of its analgesic and antipyretic action. We report in this study, a case of severe agranulocytosis revealed by septicemia with pulmonary and digestive focus, fatal in a girl of 16 year old. Through this case report, we want to promote the vigilance of medical practitioners about this known deadly drug.

Case Report

A girl student of 16-year-old was suffered from pain of ankle after a sporting activity. She had consulted a health center closest to her locality whose prescribed metamizol 1500 mg for three times a day. Two weeks later, a fever, a physical asthenia, a general malaise and myalgia were appeared. She had consulted again the general hospital of her locality. Biological examinations noted a high level of Creatin Reactive Protein greater than 96 mg/l. The test of malaria was negative. The blood cell count exam noted unexpectedly a total absence of neutrophils with leukocytes number at 3,78 g/l. The level of hemoglobin was 14 g/dl and the platelets number at 30 g/l. She was referred later, to our department for a management. The clinical examination noted a patient consciousness with average state general. Index performance status of World Health Organization (WHO) was 2. We noted a fever with 40 °C, a sclerotic jaundice and a respiratory rate at 30 cycle/min. Examination of the digestive tract noted an oral



www.heighpubs.org 035



candidiasis with no particularity in abdomen exam (Figure 1). We noted a splenomegaly type I according to Hacket stadification. Pulmonary examination revealed crackling rales in both lungs.

Biologically, the new blood cell count exam confirmed agranulocytosis with total disappearance of neutrophils with 3,99 g/l of leukocytes number, an anemia with hemoglobin level at 7 g/dl, a thrombocytopenia with platelets number at 30 g/l and a of reticulocytes at 190 g/l. The table I summarizes the series of blood cell counts exam of our patient. The biochemical report confirmed hemolytic syndrome with a blood level of conjugate bilirubin at 10 mg/l and a blood level of total bilirubin 26 mg/l. The exam for renal and hepatic function were strictly normal. The blood procalcitonin level was very high to 12 mg/l. The blood culture isolated a streptococcus pneumonia. The radiography noted pulmonary opacities in both lungs (Figure 2).

These biological results allowed us to evoke a septicemia with an infectious lung and digestive focus. We had hospitalized the patient in the isolation room and treated with triple antibiotic combining amoxicillin-clavulanic acid 3 g/days, a gentamycin 160 mg/days and Metronidazole 1500 mg/days. This treatment was accompanied by a vascular filling with cristaloid 1 l/day, a blood transfusion 500 ml and the stimulation of hematopoiesis with injection of G-CSF 300 mg/day. The evolution three day after was marked by persistence of clinical symptoms, an increase in the number of neutrophils at 0.1 g/l, leukocytes number at 4 g/l, hemoglobin at 9 g/dl, and number of platelets at 100 g/l. the patient had died on the 4th day in a severe septicemia chart and renal failure (Table 1).



Figure 1: Oral Candidiasis

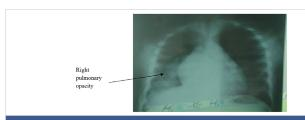

Figure 2: Right pulmonary opacity

Table 1: Serial blood cell counts.			
	Day 1	Day 2	Day 3
Leukocytes (G/L)	3,99	4,1	4
Hemoglobin level (g/dl)	7	7,8	9
Lymphocytes (G/L)	3,1	3,4	3,7
Neutrophils (G/L)	0	0,1	0,2
Blood platelets (G/L)	30	50	100

Discussion

The term agranulocytosis is defined by total disappearance of neutrophils in the peripheral blood. It is used in practice when this number is less than 0,5 g/l [1]. According to the World Health Organization, the risk of infection is high if the number of neutrophils is less than 0,5 g/l and greater if it is below 0,1 g/l [5]. The etiologies are numerous among which have been imputed some drugs. Drug-agranulocytosis is characterized by a severe and selective decrease of neutrophils in the circulating blood [1]. Metamizol is a drug belonging to the noramidopyrin family, the therapeutic class of opioid analgesics. It is known for its potential danger of causing fatal agranulocytosis. According to the WHO, novalgin-induced agranulocytosis accounts for 4.6% of all cases of agranulocytosis [6]. The first case was described in the United States in the years 1936 [7]. What had motivated its withdrawal in the United States and England. The reason for this withdrawal remains controversial by some authors, so that novalgin remains in use in some African countries, Germany, Asia and a parts of the United States [8-10]. According to Salama, et al., the mechanism by which navalgin induces agranulocytosis is immunological [11]. According to him, it's characterized by its rapid onset and severity [1]. What is found in our patient, with severe agranulocytosis until disappearance of neutrophils within two weeks of appearance. In addition, some authors have suggested that the symptoms accompanied the agranulocytosis of immunological mechanism are fever, asthenia and myalgia [1]. These symptoms were found in our patient. Furthermore, our patient had oral thrush, a lung infection that is associated with sepsis. The major infectious risk was reported by WHO with less than 0,1 g/l of neutrophils, similar to our patient [5]. Therapeutically, the management consisted to stop the drug responsible, the broad-spectrum antibiotic therapy, antiinfective measures and the use of growth factors [1,3,4,12]. Generally the evolution is favorable with rapid correction of agranulocytosis [1,8]. What is seen in our patient in whom the number of neutrophils was increased rapidly in the first week. The fatal development in our series would be the fact that she had consulted late, at the stage of severe sepsis and the isolation room is not performing in our department that was causing her death.

Conclusion

We report a case of a fatal agranulocytosis related to the use of metamizol to promote vigilance during its use.

Acknowledgement

Our thanks to all team of Clinical Hematology for their contribution during the management of this patient.

Authors contributions

After the controversies over the death of this patient during a medical meeting, Danho Nanho Clotaire recommended

Published: October 02, 2019 036



PACKO Dieu le veut Saint-cyr Sylvestre to write this manuscript. Camengo Police SM, Diakite M, Mbelesso P were in charge of bibliographic research. Boidy Kouakou, N'dhatz Comoe Emmeraude, contributed to the care of the patient during her hospitalization. Professor Koffi Kouassi Gustave participated in the correction of the article and its scientific orientation.

References

- Fillet, Georges. Agranulocytose médicamenteuse. Méd et hyg. 1984; 42: 2533-2541.
- Bassetti S. Absence of evidence is not evidence of absence. In Forum Médical Suisse 2017; 17: 1059-1060.
- Garcia S, Canionero M, Lopes G. Dipyrone-induced granulocytopenia: a case for awareness. Pharmacotherapy. 2006; 26: 440-442.
 PubMed: https://www.ncbi.nlm.nih.gov/pubmed/16503727
- Haschke M, Liechti ME. Métamizole: bénéfices et risques par rapport au paracétamol et aux AINS. Forum Med Suisse. 2017; 17: 1067–1073.
- 5. Gupta BMD. Rapport sur un cas mortel d'agranulocytose. Ind Med Gaz. 1936; 71: 589-590.

PubMed: 29013107; PubMed Central PMCID: PMC5170691.

Rollason V, Desmeules JA. Use of metamizole in children and the risk of agranulocytosis. Is the benefit worth the risk? Eur J Anaesthesiol. 2015; 32: 837-848.

PubMed: https://www.ncbi.nlm.nih.gov/pubmed/26509242

- 7. Benjamin J, Biederman J. Agranulocytic leukopenia induced by a drug related to aminopyrine. J Am Med. 1936; 107: 493-494.
- 8. Fieler M, Eich C, Becke K, Badelt G, Leimkühler K, et al. Metamizole for postoperative pain therapy in 1177 children. A prospective, multicentre, observational, post authorisation safety study. Eur J Anaesthesiol 2015; 32: 839-843.

PubMed: https://www.ncbi.nlm.nih.gov/pubmed/26086280

- Altman D, Bland J. Absence of evidence is not evidence of absence. Br Med Journ 1995: 311: 485.
- Huber M, Andersohn F, Sarganas G, Bronder E, Klimpel A, et al. Metamizole-induced agranulocytosis revisited: results from the prospective Berlin Case-Control Surveillance Study. Eur J Clin Pharmacol 2015; 71: 219-227.

PubMed: https://www.ncbi.nlm.nih.gov/pubmed/25378038

 Salama A, Schtz B, Kiefel V, Breithaupt H, Mueller-Eckhardt C. Immunemediated agranulocytosis related to drugs and their metabolites: mode of sensitization and heterogeneity of antibodies. Br J Haematol 1989; 72: 127-132.

PubMed: https://www.ncbi.nlm.nih.gov/pubmed/2788011

 Paitel JF, Stockemer V, Dorvaux V, Witz F, Guerci A, et al. Agranulocytoses aiguës médicamenteuses. Etude clinique à propos de 30 patients et évolution des étiologies sur 2 décennies. Rev méd int. 1995; 16: 495-499.

Published: October 02, 2019 037