

*Address for Correspondence: Dr. N Suganthan, Consultant, Physician and Senior Lecturer, University Medical Unit, Teaching Hospital, Jaffna, Sri Lanka, Email: drn.suganthan@yahoo.com

Submitted: 12 October 2018 Approved: 31 October 2018 Published: 01 November 2018

Copyright: © 2018 Suganthan N, et al. This is an open access article distributed under the Creative Commons Attribution License, which permits unrestricted use, distribution, and reproduction in any medium, provided the original work is properly cited

Keywords: Brooke- spiegler syndrome; Skin adnexal tumors



Case Report

Brooke-Spiegler Syndrome: A rare cause of skin appendageal tumor

N Suganthan^{1*}, S Pirasath² and DD Dikowita²

¹Consultant, Physician and Senior Lecturer, University Medical Unit, Teaching Hospital, Jaffna, Sri Lanka

²Registrar, University Medical Unit, Teaching Hospital, Jaffna, Sri Lanka

Abstract

A 51-year-old women presented with asymptomatic multiple polypoidal nodules over scalp with simultaneous papularnodular skin eruptions involving nose, nasolabial folds and forehead for 40 years duration. Her daughter also noted to be having multiple papularnodular skin eruptions involving nose, nasolabial folds and forehead which raised curiosity of possible familial condition. The punch biopsy of polypoidal nodule indicating histological evidence of spiradenoma was favour in diagnosis of Brook Spienger Syndrome. We report this case as this is a rare clinical entity.

Introduction

Brooke-Spiegler Syndrome is an autosomal dominantly inherited disorder characterized by coexistence of multiple skin adnexal tumors including spiradenomas, cylindromas and trichoepitheliomas. Only few cases of Brooke-Spiegler syndrome are reported in literature. We report a case history of 51-year-old female who presented with asymptomatic multiple polypoidal nodules over scalp with simultaneous papularnodular skin eruptions involving nose, nasolabial folds and forehead. Considering the clinical presentation and the histological evidence together supports "Brooke-Spiegler Syndrome" as the unifying diagnosis.

Case Report

A 55-year-old female presented with multiple asymptomatic slow growing skin nodules over her scalp for 15 years duration. She also had multiple papular non-tender skin eruptions over the nasal bridge and bilateral nasolabial folds since the age of 15. Her past medical history was insignificant for any seizure disorders in childhood however her own daughter who is now 21 years in age is also having multiple asymptomatic papular skin eruptions in nasal bridge and bilateral nasolabial folds ,the nose, the forehead and the upper lip since the age of 18. On examination, patient had multiple nontender discrete soft skin coloured nodules measuring 3 cm × 3 cm distributed mainly over frontal, parietal and over the vertex of the scalp (Figure 1). Each nodule had a wide pedunculated base and they did not bleed on touch. She also had multiple rounded, skin – coloured, firm papules measuring 2 mm×8 mm in diameter located mainly on the nasolabial folds, the nose, the forehead and the upper lip. Her skin lesions were limited to the face and scalp. Rest of the systemic examination was unremarkable.

The punch biopsy of one of the nodules revealed intradermal well circumscribed lesion with asoloid cells; the stroma shows hyaline sclerosis and overlying epidermis appear normal (Figure 2). A final diagnosis of benign adnexal tumor suggestive spiradenoma was made.



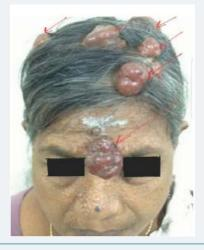

Figure 1: Multiple non-tender discrete soft skin coloured nodules measuring 3cm × 3cm distributed mainly over frontal, parietal and over the vertex of the scalp and firm papules measuring 2-8mm in diameter located mainly on the nasolabial folds, the nose, the forehead and the upper lip.

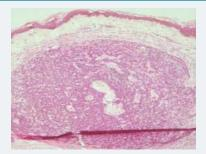

Figure 2: The punch biopsy of one of the nodules revealed intradermal well circumscribed lesion with asoloid cells; the stroma shows hyaline sclerosis and overlying epidermis appear normal.

Discussion

Spiradenoma is a rare form of skin appendage tumor and commonly located in scalp, the neck and the upper part of the body [1]. Lesions usually manifest as 1cm diameter gray, pink, purple or blue solitary nodules, however our patient had fairly large nodules largest measuring 3×3 cm distributed over scalp. Though they can be painful in paroxysms, patient denied any sensory symptoms involving these nodules.

Most often spiradenoma behaves as a benign skin adnexal tumor however there are few case reports on malignant spiradenomas in literature. Malignant spiradenomas can occur denovo but its occurrence in long standing unchanged cutaneous nodule with recent enlargement and ulceration forms the commonest presentation. There are reported cases of malignant breast spiradenoma with histological features showing carcinosarcomatous conversion [2]. They can also have distant metastasis to regional lymph nodes, bone, lungs, brain and liver which in turn indicates poor prognosis and highlights the need for close follow up.

Brook-Spiegler syndrome constitute occurrence of multiple spiradenomas together with multiple cylindromas and trichopitheliomas [3]. Cylindromas are benign skin appendage tumors. The cellular origin of cylindromas remains unknown however both spiradenomas and cylindromas exhibit apocrin, eccrine, secretory and ductal features. Triochoepithelioma is described as a benign adnexal neoplasm and its familial nature is well established. The gene responsible for familial trichoepithelioma is located on band 9p21 [4]. Trichoepitheliomas occurring in association with Brook-Spiegler syndrome is caused by mutations of the cylindomatosis oncogene (CYLD), which maps to 16q12q13 [4] and it exhibit autosomal dominant inheritance pattern.

Published: November 01, 2018



Our patient presented with asymptomatic multiple large discrete polypoidal lumps over the scalp with numerous papularnodular skin eruptions over nose, nasolabial folds and upper lip clinically suggestive of multiple trichoepitheliomas and histological findings of biopsy of large scalp nodule compatible with spiradenoma collectively supports, Brook- Spiegler syndrome as a unifying diagnosis. Occurrence of relatively large polypoidal lumps with longstanding history in this patient warrants close follow up, for early detection of any malignant transformation.

References

- Ekmekci TR, Koslu A, Sakiz D. Congenital blaschkoid eccrine spiradenoma on the face. Eur J Dermatol. 2005; 15: 73-74. Ref.: https://goo.gl/Kptefn
- de Andrés Gómez A, Navarro Moratalla C, Villalba Ferrer F, Sabater Marco V, García-Vilanova A, et al. Malignant eccrine breast spiradenomas. A case report and literature review. Int J Surg Case Rep. 2015; 15: 81-84. Ref.: https://goo.gl/QzzVqM
- Bumgardner AC, Hsu S, Nunez-Gussman JK, Schwartz MR. Trichoepitheliomas and eccrine spiradenomas with spiradenoma/cylindroma overlap. Int J Dermatol. 2005; 44: 415-417. Ref.: https://goo.gl/tqp7T3
- Bowen S, Gill M, Lee DA, Fisher G, Geronemus RG, Vazquez ME, et al. Mutations in the CYLD gene in Brooke-Spiegler syndrome, familial cylindromatosis, and multiple familial trichoepithelioma: lack of genotype-phenotype correlation. J Invest Dermatol. 2005; 124: 919-920. Ref.: https://goo.gl/MWUAy8

Published: November 01, 2018